DEPARTMENT OF PATHOLOGY AND LABORATORY MEDICINE

PH (208) 529-6050 · FAX (208) 529-7085 EASTERN IDAHO REGIONAL MEDICAL CENTER 3100 CHANNING WAY IDAHO FALLS, ID 83404



Ezra Ellis, M.D. Rebecca Shanesmith, M.D. Matt Tannenbaum, M.D. Gabriele Teermann, M.D. Mark Anderson, PA-C, M.H.S.

www.ifpath.com

PATHOLOGY REPORT

PATIENT: Doe, John ACCESSION NUMBER: S06-11111

 D.O.B.
 01/01/1960
 AGE: 47 yrs
 SEX: M
 DATE COLLECTED: 05/28/2006

 PHYSICIAN:
 BLOGS, FRED
 DATE RECEIVED: 05/29/2006

 ORIGIN
 Blogs Clinic
 DATE REPORTED: 05/30/2006

DIAGNOSIS:

SCALP, PUNCH BIOPSY: CYLINDROMA

Jigsaw Pattern of a Cylindroma

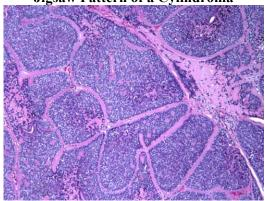

GROSS DESCRIPTION:

Labeled with the patient's name and designated SCALP, received in formalin is a 1 x 1 x 1cm circular uniform skin punch, submitted in 1 cassette.

MICROSCOPIC DESCRIPTION:

Variously-sized, crowded, discrete aggregations of epithelial cells, some of which contain tubules are surrounded by rims of homogeneous eosinophilic material.

A. Pathologist M.D.

A. Pathologist, MD